

Histopathologic survey on lung necropsy specimens of 15 patients who died from COVID-19: A large study from Iran with a high rate of anthracosis

Siavash Kooranifar¹, Alireza Sadeghipour², Taghi Riahi^{1*} , Azadeh Goodarzi^{3*} , Sanaz Tabrizi¹, Navid Davoody¹

Received: 16 Sep 2020

Published: 17 May 2021

Abstract

Background: In the pandemic era of Coronavirus disease 19 (COVID-19), one of the most important issues is the nature of real pathological events that occur during disease course in different parts of the body. There are several ways to know more about COVID-related histopathological events, such as tissue sampling which means biopsy from the tissues of either live people or necropsy/autopsy of people who died from COVID-19.

Methods: We conducted an original study for assessing histopathological findings of lung necropsy samples collected from 15 Iranian patients. The continuous variables were presented as mean and standard deviation, and for the qualitative data on histopathological findings, the percentage or qualitative scores (0 to +3) were used.

Results: We found similar presentations of COVID-related histopathologic events regarding percentage and severity in pulmonary tissue, including lymphocytic infiltrations, inflammatory infiltrations of septal and perivascular areas, desquamated type 2 pneumocytes, hyaline membrane changes, fibrin material depositions, abnormal changes of alveolar capillaries, presence of megakaryocytes, PMN infiltrations, septal necrosis, microabscess formation and bacterial colony formation. Also, we found few interesting features which were not completely compatible with previous similar studies or newly reported by ours as a high percentage of anthracosis (86%: 13 patients) that was not clearly reported in other previous studies, also a lower percentage of microthrombotic vascular lung injuries (20%: 3 patients), and a higher percentage of viral cytopathic effects (27%: 4 patients).

Conclusion: This article suggests a greater need for evaluating the autopsy samples of COVID-19 patients to provide better management strategies and propose the question of whether anthracosis may be a mortality risk factor in COVID-19 patients.

Keywords: COVID-19, Autopsy, Necropsy, Biopsy, Tissue Sampling, Histopathology, Lung, Anthracosis

Conflicts of Interest: None declared

Funding: None

**This work has been published under CC BY-NC-SA 1.0 license.*

Copyright © Iran University of Medical Sciences

Cite this article as: Kooranifar S, Sadeghipour A, Riahi T, Goodarzi A, Tabrizi S, Davoody N. Histopathologic survey on lung necropsy specimens of 15 patients who died from COVID-19: A large study from Iran with a high rate of anthracosis. *Med J Islam Repub Iran.* 2021 (17 May);35:63. <https://doi.org/10.47176/mjiri.35.63>

Introduction

In the pandemic era of COVID-19, one of the most important issues is the nature of real pathological events that

Corresponding author: Dr Taghi Riahi, riahi.t@iums.ac.ir
Dr Azadeh Goodarzi, goodarzi.a@iums.ac.ir

¹ Department of Internal Medicine, School of Medicine, Rasool Akram Medical Complex, Iran University of Medical Sciences, Tehran, Iran

² Department of Pathology and Oncopathology Research Center, Rasool Akram Medical Complex, Iran University of Medical Sciences, Tehran, Iran

³ Department of Dermatology, Rasool Akram Medical Complex, Iran University of Medical Sciences, Tehran, Iran

↑What is “already known” in this topic:

A critical point for better management of COVID-19 is: knowing more about exact pathomechanisms of events in different organs during disease course and COVID-related histopathological events like tissue sampling, either biopsy or necropsy/autopsy of died people, collecting from different populations.

→What this article adds:

In lung necropsy of 15 Iranian patients, we found similar presentation of histopathologic events compared with previous similar studies: A high percentage of anthracosis and viral cytopathic effects, and a lower percentage of microthrombotic vascular lung injuries, suggesting some probable differences in pathologic events among different populations.

occur during disease course in different parts of the body.

There are many articles about necropsies (core needle biopsies) and autopsies of different internal organs of patients with COVID-19, especially lung, cardiac and liver (1-7).

In the lung, cytopathic effects – usually with no obvious intranuclear or intracytoplasmic viral inclusions – could be identified as multinucleated syncytial cells with atypically enlarged pneumocytes characterized by large nuclei, amphophilic granular cytoplasm and prominent nucleoli in intra-alveolar spaces. Fibrotic pathogenic events especially in the lung, proteinaceous exudates as large protein globules, vascular congestion accompanied by the inflammatory clusters of fibrinoid materials, multinucleated giant cells; pneumocyte hyperplasia and bilateral diffuse alveolar damage (DAD) with cellular fibromyxoid exudates are other histopathologic events. Desquamated pneumocytes and hyaline membrane formation – suggesting interstitial mononuclear inflammatory infiltrates – also have been reported in ARDS dominated by lymphocytes (1, 2). The main histopathologic findings of the lung are diffuse alveolar damage (DAD) including injury to the alveolar epithelial cells, hyaline membrane formation and pneumocytes type II proliferation. Fibrotic degeneration consists of the fibroblastic proliferation of the extracellular matrix, and fibrin cluster formation. In the case of high intra-alveolar neutrophilic infiltrations, bacterial superinfection could be considered. Changes in the liver and heart are likely secondary or related to the underlying diseases or drug dependent (especially about the liver). The liver may exhibit mild lobular infiltration by small lymphocytes, and centrilobular sinusoidal dilation along with patchy necrosis; and the heart may show mild focal fibrosis and mild myocardial hypertrophy (3).

DAD, including hyaline membrane formation, could be seen in all patients, even non-intubated ones; it is similar to histopathologic features of coronavirus as the severe acute respiratory syndrome (SARS). In the heart, individual cell necrosis, without lymphocytic myocarditis, is the most characteristic finding. Secondary pulmonary infection by microorganisms is of great concern nowadays. The central nervous system did not show any involvement. In recent studies, it had been shown that the most important findings in pulmonary tissue are the small vessel and capillary thrombosis and microangiopathy with associated haemorrhage that may be the main cause of death. Severe endothelial injury, associated with the presence of intracellular virus, disrupted cell membranes, and widespread thrombosis with microangiopathy, could be characteristic features of lung involvement in COVID-19; so that alveolar capillary microthrombi could be sometimes more prevalent than patients with influenza and new vessel growth (intussusceptive angiogenesis) could be 2.7 times more than patients with influenza (4-6).

A pathological survey in 23 cases of autopsy from United States (7) showed that SARS-COV-2 infection should be considered a systemic viral infection that predominantly involves the lung and heart; in the lung, it presents as an acute interstitial pneumonia with prominent diffuse alveolar damage (DAD), intra- and extravascular fibrin deposi-

tions, intervascular neurophilic entrapments, and microvascular thrombotic events. About 20% of the patients may show major pulmonary thromboemboli and also infarcts and/or hemorrhage as a consequence. In non-hemorrhagic areas, interstitial lymphocytic pneumonitis with intra-alveolar fibrin deposits with no hyaline membranes could be seen that is a clue for transition to an acute fibrinous and organizing pneumonia. Multifocal cardiac injuries as acute lymphocytic myocarditis or lymphocytic pericarditis or multifocal acute injury of cardiomyocytes without any inflammatory cellular infiltration, all could be seen. In other vital organs, the depletion of splenic white pulp, focal hepatocellular degeneration and rarely glomerular capillary thrombosis may be the associated features. Moreover, evidence of chronic heart involvement as hypertensive left ventricular hypertrophy, dilated cardiomyopathy, and hypertrophic cardiomyopathy were found in some cases that all were observed as well. Autopsy findings support the direct viral-induced injury of multiple organs like the heart and lungs in the setting of indirect viral-host interactions, which result in procoagulant state and coagulopathic events and pro-inflammatory-cytokine storms. Increased risk for pulmonary thrombotic microangiopathy in addition to the development of deep vein thromboses and major pulmonary thromboembolism could be a fatal picture of new corona virus necessitates early work up for detection and management of coagulopathy in the disease course and use of prophylactic anticoagulants while hospitalization that could be vital when accompanied by the other supportive and therapeutic cares regarding better oxygenation and perfusion.

Considering the different manifestation of the predominance of COVID-19 and its presentation to somehow different over time and in different societies, and apparently multifaceted nature of this global disorder, reliable information of medical records of different societies and geographic locations, including postmortem histopathological findings seems to be very valuable. Analysis of these original data in the future may help to obtain more practical approaches toward the patients, especially in the case of genetic differences affecting the final outcomes of COVID-19. In this original study, we described histopathological findings of necropsy obtained from 15 Iranian patients died from COVID-19.

Methods

In this original large case series, patients with a diagnosis of COVID-19 hospitalized in April and May 2020 in Rasool Akram Medical Complex affiliated to Iran University of Medical Sciences who died during disease course were included. In less than 12 hours after their death, patients underwent transthoracic core needle necropsy in accordance with the complete health protocols that was performed from the fifth intervertebral midclavicular space, anterior axillary and the second midclavicular intercostal space by 16G biopsy needles. The sample was immediately placed in a media containing 8cc of 4% formaldehyde solution and the patient specification label was affixed to the container. Then, the sample transferred to the histopathology laboratory under completely hygienic con-

ditions. In the laboratory, the samples were placed inside a safety container. Outside layer of the samples' container was disinfected with 70% ethanol solution. After 48 hours, the samples were routinely prepared for histopathologic survey. Formaline-fixed samples were placed into paraffin blocks and prepared in 3-micron histological sections at 6 levels, stained with hematoxylin and eosin, and examined histopathologically. The continuous variables were presented as mean and standard deviation and for the qualitative data on histopathological findings the percentage or qualitative scores (0 to +3), were used. The SPSS Statistics version 22 was used and p value <0.05 was considered as statistically significant.

Results

This study was conducted based on the data available from 15 hospitalized COVID-19 patients who were administered in April and May 2020 and died due to the disease complications. Median age of the patients was 80 (IQR 75.0-90.0) years old (55-93) and they were predominantly male (73.3% (11 patients) male and 26.7% (4 pa-

tients) female). The mean age of patients was 80.33 ± 11.60 years. The mean SPO₂ at the time of admission was $77.40 \pm 28.85\%$. The average length of hospitalization before death was about 2-3 weeks. Preliminary examinations showed that 80% (12) of the patients had evident sign and symptoms of the disease including fever, cough, shortness of breath (Dyspnea) and weakness and 20% (3) only expressed cough and fever. Further examinations revealed that 80% of the cases suffered from comorbidities such as senile brain atrophy (6) (based on results of brain CT scan), HTN (3), BPH+CVA+HTN+CABG (2), and DM (2). All patients showed lung involvement based on chest CT Scans. These results indicated that the majority of lesions were bilateral and peripheral; patchy lesions were primarily detected in lower sections or pleural areas; meanwhile, the nodular lesions were primarily detected in bronchovascular bundles. As mentioned, bilateral and peripheral involvement was the most predominant radiologic finding in CT scan images (86.7%: 13 patients).

The patient's histopathological features are presented in Table 1, and microscopic images of some histopathological findings were demonstrated in Figures 1-5.

Table 1. Histopathologic findings of lung necropsies in 15 Iranian patients

Characteristics		Frequency	Percent
Lymphocytic infiltration	Less than 25% (+1) in necropsy samples	6	40.0
	25%-50% (+2) in necropsy samples	8	53.3
	More than 50% (+3) in necropsy samples	1	6.7
Location of Infiltrate	Alveolar septa	6	40.0
	Alveolar septa+perivascular	9	60.0
Microthrombi	Absent	12	80.0
	Present	3	20.0
Anthraxis	Absent in necropsy samples	2	13.3
	Less than 25% (+1) in necropsy samples	10	66.7
	25%-50% (+2) in necropsy samples	3	20.0
Desquamated type2 pneumocytes	Absent in necropsy samples	4	26.7
	Less than 25% (+1) in necropsy samples	6	40.0
	25%-50% (+2) in necropsy samples	3	20.0
	More than 50% (+3) in necropsy samples	2	13.3
Viral inclusion cytopathic effects	Absent	11	73.3
	Present	4	26.7
Hyaline membrane changes	Absent in necropsy samples	3	20.0
	Less than 25% (+1) in necropsy samples	6	40.0
	25%-50% (+2) in necropsy samples	4	26.7
	More than 50% (+3) in necropsy samples	2	13.3
Fibrin deposition	Absent in necropsy samples	4	26.7
	Less than 25% (+1) in necropsy samples	8	53.3
	25%-50% (+2) in necropsy samples	3	20.0
Alveolar Capillaries	Inflammation, edema	2	13.3
	Inflammation, edema and thrombosis	1	6.7
	Surrounded with edema	10	66.6
	surrounded with edema & PMN infiltration	1	6.7
	surrounded with edema+fibrous thickening	1	6.7
Megakaryocytes	Absent	5	33.3
	less than 3 in whole slide	7	46.7
	≥3 in whole slide	3	20.0
PMN in wall	Mild or focal	12	80.0
	Moderate	2	13.3
	Severe	1	6.7
Septal necrosis	Absent	12	80.0
	Extensive	1	6.7
	Focal	2	13.3
Microabscess	Absent	13	86.7
	Extensive	1	6.7
	Focal	1	6.7
Bacterial colonies	Negative	14	93.3
	Present	1	6.7

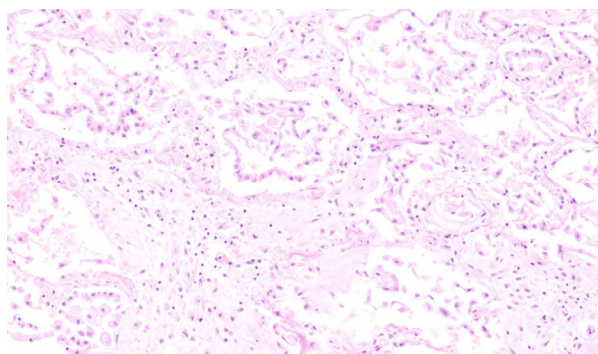

Fig. 1. Septal edema, inflammation and diffuse hyperplasia of type II pneumocytes (H&E, X 100)

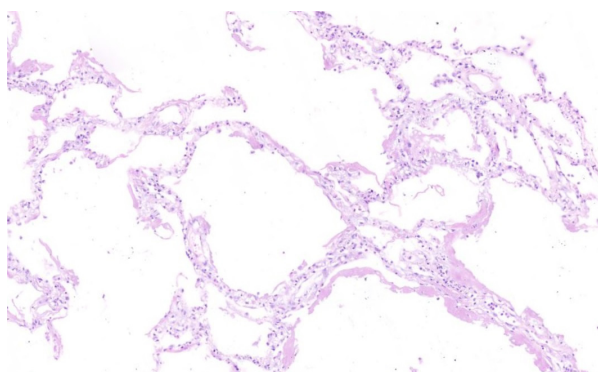

Fig. 2. Hyaline membranes on the surface of alveolar spaces (H&E, X 100)

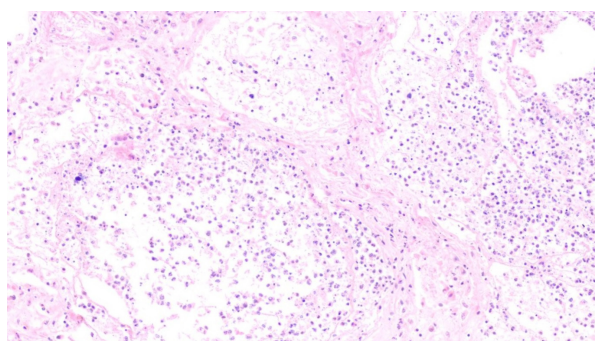

Fig. 3. Alveolar necrosis (H&E, X 100)

In the [Supplementary file](#) (Tables 2-6) that are attached to the main document, we demonstrated demographic characteristics of the patients and the disease also the laboratory, paraclinical and radiographic data of all patients. In the mentioned tables, rows 1 to 15 refer to a specific patient from number 1 to 15.

In lung necropsies of 15 Iranian patients, we found that all samples had lymphocytic infiltrations that in 60% of the cases were moderate to severe. Sixty percent of the patients showed inflammatory infiltrations in both alveolar septa and perivascular areas. Eighty percent of our samples did not show any evidence of angiopathies or microthrombotic events. Eighty six percent of the samples showed some degrees of anthracosis. About 73% (11) of the samples showed desquamated type 2 pneumocytes that in 33% (5) of the cases were moderate to severe. Viral cytopathic effects were only evident in 27% (4) of the samples. Hyaline membrane changes

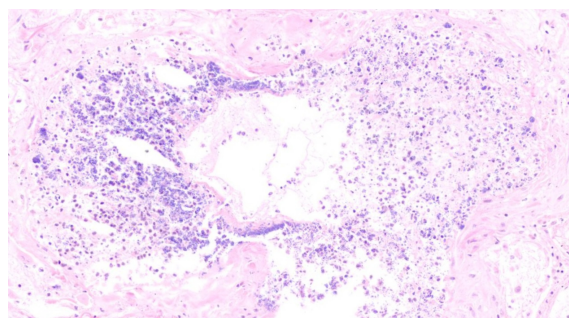

Fig. 4. Alveolar necrosis with bacterial colonisation (H&E, X 100)

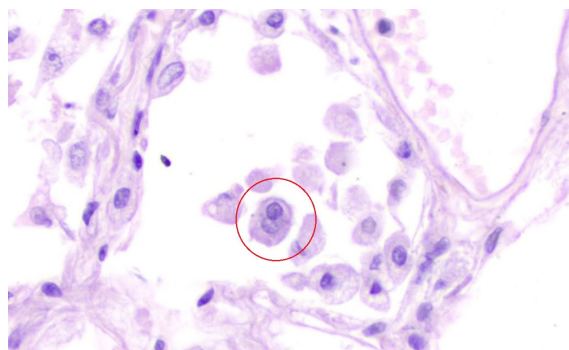

Fig. 5. Detached atypical pneumocyte, having enlarged nuclei with intranuclear inclusion (H&E, X 400)

were found in 80% (12) of the cases; in 50% of cases (6), it was moderate to severe. About 73% (11) of the samples were found to have mild to moderate fibrin material depositions. In 70% (10) of the cases, alveolar capillaries were surrounded by edema, and megakaryocytes were present in 70% (10) of the samples as well. Mild or focal PMN infiltrations were evident in the wall of 80% of the cases. Septal necrosis, microabscess and bacterial colonies were evident in only 20% (3), 13% (2) and 7% (1) of the cases, respectively. The number and percents have been shown by detail in [Table 1](#).

Discussion

Corona viruses are major pathogens of the respiratory system, causing different diseases, and now the novel corona virus (COVID-19) is one of the biggest catastrophic event of the century and global-pandemic with a high mortality rate, approximately 20% in some studies, and is 30-60 times more fatal than the common annual Influenza. However, there are still lots of unknown aspects of this fatal infection especially about patients who have been died by COVID-19 (8-12).

Based on autopsies, it could be said that COVID-19 is a systemic disease with major pulmonary and cardiovascular involvements in a setting of cytokine storm and inflammatory hypercoagulable state which could also cause susceptibility to microangiopathy and micro/macro thrombotic events (7). The lung primarily could be involved by virus itself and other internal organs even skin could be involved secondary to virus-host interactions which results in severe inflammatory storms.

In the pandemic area, assessing original data of the patients from different population with different genetic characteristics and geographic areas with various envi-

ronmental factors which may affect disease presentations and courses is of great value for better approach to the patients in a wide spectrum of important issues such as preventive, diagnostic, prognostic and therapeutic fields. In this regards, data of died COVID patients is of great concern to be evaluated, which we have done it in this study on Iranian patients, so far.

There are several ways to know more about COVID-related histopathological events such as tissue sampling; it means either biopsy from the tissues of affected live people or necropsy/autopsy from people died from COVID-19. For better approach to COVID-19, (like many other unknown or lesser-known diseases), a better knowledge about underlying pathophysiologic events is really needed and valuable which also helps to choose more proper and targeted therapies. In this regard, necropsy and autopsy of internal organs and the subsequent histopathological surveys are practical diagnostic approaches, considering the ethical and legal rules (13-15).

Based on previous studies, bilateral diffuse alveolar damage (DAD), proteinaceous exude, pneumocyte hyperplasia, hyaline membrane formation, syncytial giant cells formation, interstitial fibrosis, vascular lumen stenosis, microthrombosis formation, alveolar cavity congestion, desquamation and squamous metaplasia in alveolar epithelial cells and inclusion viral bodies are the histopathological events in the lung of the patients, who were died from COVID that we have listed from the highest to lowest frequency, respectively (1-7).

The result of our study was to a large extent compatible with the results of other previous similar studies, but there were some surprising findings including: a high percentage of anthracosis (86%) in the dead patients that was not clearly reported in other previous studies; and also, a lower percentage of microthrombotic vascular lung injuries (20%) and a higher percentage of viral cytopathic effects (27%) compared with other similar studies. Other features such as percentage and severity of lymphocytic infiltrations, inflammatory infiltrations of septal and perivascular areas, desquamated type 2 pneumocytes, hyaline membrane changes, fibrin material depositions, abnormal changes of alveolar capillaries, presence of megakaryocytes, PMN infiltrations, septal necrosis, microabscess formation, and bacterial colony formation, were reported similar to other previous studies.

The term anthracosis means black pigmentation of mucosal and submucosal area of the tracheobronchial tree, also pulmonary parenchyma, or being induced by deposition of carbon, silica, or quartz in macrophages that results in black pigmentation. In many countries, chronic airway diseases are correlated with indoor pollutions, but the most cases of anthracofibrosis have been found in Iran and Korea which was compatible with our findings too; so, considering the prevalence of anthrax in necropsy samples of this study, anthracosis could be proposed as a risk factor of mortality in patients with COVID and its structural, and functional effects on cellular immunity and parenchymal defense mechanisms may be proposed and needed to further studied (16, 17).

In patients without anthracosis, the main pattern of chest

CT scan was ground glass opacities and atelectasis; also in patients with the highest degree of anthracosis, we found more emphysema and hyperinflation in CT scans. Since we had no control group and had only 15 patients, we do not know that these findings could be incidental or statistically significant with a higher sample size. All patients with viral cytopathic effects in pulmonary tissue showed ground glass opacities in the chest CT scans. Disseminated centriacinar emphysema and ground glass opacities were found in the chest CT of the patients who had microthrombi in lung necropsy.

Overall, regarding the histopathologic findings in the patients with the highest degree of anthracosis, it should be noted that HTN was among the most prevalent past medical histories, and the average days of hospitalization was lower (about 6-7 days) than the average days of hospitalization of all patients (about 2-3 weeks). Lymphocytic infiltrations were mild and predominantly in septal and perivascular areas; desquamated type 2 pneumocytes and hyaline membrane changes were <25%, fibrin material depositions; abnormal changes of alveolar capillaries like surrounded edema and presence of megakaryocytes, and PMN infiltrations were mild, and septal necrosis, microabscess formation, bacterial colony and any cytopathic effects did not observed. Microthrombi were observed in about 30% of the cases. It may be interpreted a lower hospitalization days before occurrence of death and little higher rates of microthrombi and lower cytopathic effects of necropsy samples in patients with a higher degree of anthracosis that needs more evaluation in future studies and to compare with other studies especially articles of similar geographic area (18).

As we know, COVID-19 is a fatal systemic disease with major pulmonary involvements and a lot of unknown aspects especially about patients who have been died by virus, which needs more investigations in different populations (8-12). The authors of this study have also focused on multi-potential drugs and specific manifestation of COVID in patients with specific disorders and comorbidities (19-29). After great investigation, we know that many real findings about COVID-19 may be found by more exact focus on all probable pathomechanisms of this disorder especially by studies in the field of autopsy or necropsy.

Conclusion

Based on findings obtained from our samples, we found similar presentation of histopathologic events regarding percentage and severity including: lymphocytic infiltrations, inflammatory infiltrations of septal and perivascular areas, desquamated type 2 pneumocytes, hyaline membrane changes, fibrin material depositions, abnormal changes of alveolar capillaries, presence of megakaryocytes, PMN infiltrations, septal necrosis, microabscess formation and bacterial colony formation. Moreover, we found few interesting features which were not completely compatible with previous similar studies or newly reported by ours as: a high percentage of anthracosis (86%) that was not clearly reported in other previous studies, also a lower percentage of microthrombotic vascular lung inju-

ries (20%), and a higher percentage of viral cytopathic effects (27%). It seems that anthracosis could be proposed as a risk factor for mortality in COVID patients especially in Iranian population. These findings suggest more need to evaluate autopsy samples of patients with COVID-19 for better understanding of pathological events which result in death; comparing the results of different populations of different ethnics and geographic areas for better management strategies in different patients with various genetic predispositions may affect our preventive or therapeutic approaches.

Study limitations

Since we did not have a concurrent control group and had only 15 necropsy samples, straight forward recommendations about some expected and incidental histopathologic findings is not possible but we hypothesized some comments based on findings of this study.

Acknowledgement

The authors would like to thank Rasool Akram Medical Complex Clinical Research Development Center (RCRDC) for its technical and editorial assists.

Conflict of Interests

The authors declare that they have no competing interests.

References

- Xu Z, Shi L, Wang Y, Zhang J, Huang L, Zhang C, et al. Pathological findings of COVID-19 associated with acute respiratory distress syndrome. *Lancet Respir Med*. 2020.
- Casella M, Rajnik M, Cuomo A, Dulebohn SC, Di Napoli R. Features, Evaluation and Treatment Coronavirus (COVID-19). StatPearls. Treasure Island (FL): StatPearls Publishing StatPearls Publishing LLC.; 2020.
- Tian S, Xiong Y, Liu H, Niu L, Guo J, Liao M, Xiao SY. Pathological study of the 2019 novel coronavirus disease (COVID-19) through postmortem core biopsies. *Modern Pathol*. 2020.
- Fox SE, Akmatbekov A, Harbert JL, Li G, Brown JQ, Vander Heide RS. Pulmonary and cardiac pathology in African American patients with COVID-19: an autopsy series from New Orleans. *Lancet Respir Med*. 2020.
- Ackermann M, Verleden SE, Kuehnel M, Haverich A, Welte T, Laenger F, et al. Pulmonary Vascular Endothelialitis, Thrombosis, and Angiogenesis in Covid-19. *N Engl J Med*. 2020 May 21.
- Schaller T, Hirschi K, Burkhardt K, Braun G, Trepel M, Markl B, et al. Postmortem Examination of Patients With COVID-19. *JAMA*. 2020.
- Buja LM, Wolf DA, Zhao B, Akkanti B, McDonald M, Lelenwa L, et al. The emerging spectrum of cardiopulmonary pathology of the coronavirus disease 2019 (COVID-19): Report of 3 autopsies from Houston, Texas, and review of autopsy findings from other United States cities. *Cardiovasc Pathol*. 2020;48:107233.
- Casella M, Rajnik M, Cuomo A, Dulebohn SC, Di Napoli R. Features, Evaluation and Treatment Coronavirus (COVID-19). StatPearls. Treasure Island (FL): StatPearls Publishing StatPearls Publishing LLC, 2020.
- Cennimo DJ, Bronze MS. Coronavirus Disease 2019 (COVID-19). *Medscape Updated*. 2020.
- Baud D, Qi X, Nielsen-Saines K, Musso D, Pomar L, Favre G. Real estimates of mortality following COVID-19 infection. *Lancet Infect Dis*. 2020;20:773.
- Zhou F, Yu T, Du R, Fan G, Liu Y, Liu Z, et al. Clinical course and risk factors for mortality of adult inpatients with COVID-19 in Wuhan, China: a retrospective cohort study. *Lancet*. 2020.
- Wu C, Chen X, Cai Y, Zhou X, Xu S, Huang H, et al. Risk Factors Associated With Acute Respiratory Distress Syndrome and Death in Patients With Coronavirus Disease 2019 Pneumonia in Wuhan, China. *JAMA Int Med*. 2020;180(7):934-943.
- Hanley B, Lucas SB, Youd E, Swift B, Osborn M. Autopsy in suspected COVID-19 cases. *J Clin Pathol*. 2020.
- Santurro A, Scopetti M, D'Errico S, Fineschi V. A technical report from the Italian SARS-CoV-2 outbreak. Postmortem sampling and autopsy investigation in cases of suspected or probable COVID-19. *Forensic Sci Med Pathol*. 2020: 1-6.
- Mao D, Zhou N, Zheng D, Yue J, Zhao Q, Luo B, et al. Guide to forensic pathology practice for death cases related to coronavirus disease 2019 (COVID-19) (Trial draft). *Forensic Sci Res*. 2020;5:1:1-7.
- Jamaati H, Sharifi A, Mirenayat MS, Mirsadraee M, Amoli K, Heidarnazhad H, et al. What Do We Know about Anthracofibrosis? A Literature Review. *Tanaffos*. 2017;16(3):175-189.
- Jiang XQ, Mei XD, Feng D. Air pollution and chronic airway diseases: what should people know and do? *J Thorac Dis*. 2016;8(1):E31-E40.
- Montazer F, Divsalar F, Nokiani A, Tavirani M, Gharab S, Moosavi S, et al. Histopathologic findings in COVID-19 Autopsies from Iran: A comprehensive report of laboratory, chest Computed tomography (CT) and morphology findings. *Authorea Preprints*. 2020 Jun 1.
- Seirafianpour F, Mozafarpour S, Fattahi N, Sadeghzadeh-Bazargan A, Hanifiha M, Goodarzi A. Treatment of COVID-19 with pentoxifylline: Could it be a potential adjuvant therapy? [published online ahead of print, 2020 May 30]. *Dermatol Ther*. 2020;e13733.
- Nobari NN, Goodarzi A. Patients with specific skin disorders who are affected by COVID-19: What do experiences say about management strategies? A systematic review [published online ahead of print, 2020 Jun 18]. *Dermatol Ther*. 2020;e13867.
- Seirafianpour F, Sodagar S, Pour Mohammad A, P Panahi, S Mozafarpour, S Almasi, et al. Cutaneous manifestations and considerations in COVID-19 pandemic: A systematic review [published online ahead of print, 2020 Jul 8]. *Dermatol Ther*. 2020;e13986.
- Mohamadi MM, Goodarzi A, Aryannejad A, Fattahi N, Alizadeh-Khoi M, Miri S, et al. Geriatric challenges in the new coronavirus disease-19 (COVID-19) pandemic: A systematic review. *Med J Islam Repub Iran*. 2020;34(1):841-848.
- Faiz SHR, Riahi T, Rahimzadeh P, Nikoubakht N. Commentary: Remote electronic consultation for COVID-19 patients in teaching hospitals in Tehran, Iran. *Med J Islam Repub Iran*. 2020;34(1):217-218.
- Sadeghzadeh-Bazargan A, Behrangi E, Goodarzi A. Systemic retinoids in the COVID-19 era – are they helpful, safe, or harmful? a comprehensive systematized review study. *Iran J Dermatol*. 2020;23(Suppl.1):S9-12.
- Sadeghzadeh-Bazargan A, Behrangi E, Goodarzi A. Cytokine storm and probable role of immunoregulatory drugs in COVID-19: A comprehensive review study. *Iran J Dermatol*. 2020;23(Suppl.1):S13-18.
- NajarNobari N, Seirafianpour F, Mashayekhi F, Goodarzi A. A systematic review on treatment-related mucocutaneous reactions in COVID-19 patients. *Dermatol Ther*. 2020;e14662.
- Atefi NS, Behrangi E, Mozafarpour S, Seirafianpour F, Peighambari S, Goodarzi A. N acetylcysteine and coronavirus disease 2019: May it work as a beneficial preventive and adjuvant therapy? A comprehensive review study. *J Res Med Sci*. 2020;25:109.
- NajarNobari N, Montazer F, Seirafianpour F, Nikkhah F, Aryanian Z, Goodarzi Z. A comprehensive review of histopathologic changes and cellular events of various organs in patients with COVID-19. *J Cell Mol Anesth*. 2021;6(1).
- Mohamadi M, Fattahi N, Goodarzi A, Alizadeh-Khoi M, Miri Sh, Hekmat H, et al. A Comprehensive Review on COVID-19 Infection and Comorbidities of Various Organs. *Acta Med Iranica*. 2021;59(1):4-14.

Supplementary files

Table 2. Demographic data of patients and some disease characteristic when admitted to hospital

NU	A	S	Days of Hospitalization	SYM	VS	PMH	DH	PCR COVID	TROP	WBC	HB
1	88	M	11	DP Cough	SO2:92% RR:18 PR:95 T:36.5	BPH CVA HTN CABG	-----	NEG	27.3 296.4	4.8(SEG:89% L: 8%) 7 11.9	13.2 13.9 13.7
2	65	M	16	DP Fever Chills	SO2:80% RR:16 PR:111 BP:95/67	DM	-----	NEG		7.9(SEG:68.3%L:23.7%) 8.5 10	14.5 12.3 13.1
3	79	M	6	Weak P cough	-----	HTN Recent CVA History of 2 angiographies. Pelvic fracture surgery	ASA other drugs not known	NEG	257.6 137	16.2 9 11	13.6 12.7 9.8
4	89	M	11	Weak DP N&V	SO2:91% RR:14 PR:81 T:37.3 BP:135/75	BPH Alzheimer	AMANTADIN TOLTERODIN	NEG		16.9(SEG:87%L:8.8%) 9.5 10.6	13.5 9.8 9.8
5	76	M	11	DP D. cough Anorex	SO2:92% RR:20 PR:90 T:38 BP:160/90	HTN CABG PTE	ASA LOSARTAN	NEG		3.5(SEG:23%L:31%) 22.8 19.7(SEG:68% L:10%)	14.6 14.2 12.4
6	90	F	23	DP Cough Fever	SO2:75% RR:22 PR:82 T:37 BP:120/80	HF Alzheimer	DONEPEZIL N.C 2.6 ATORVASTATIN ASA DILTIAZEM METOTAL ALPRAZOLAM DEPAKIN LOSARTAN AMILODIPIN SPRAY SEROFLO	NEG	163 141 117	12.3(SEG:77%L:8%) 11.3 12.3(SEG:75% L:15%)	14.3 9.5 9.1
7	90	F	2	DP Cough Fever Chills	SO2:92% RR:18 PR:18 T:36.6	HTN		NEG		14.9(SEG:82.9%L:6.85)	11
8	75	M	28	Weak Fever LOC U.I	SO2:95% RR:14 PR:80 T:37 BP:100/60	DM	-----	NEG		16(SEG:85.1%L:7.4%) 11.3(SEG:81.2% L:12.9) 13.8	9.5 10.8 8
9	93	M	13	LOC	BP:220/180	HTN	-----	NEG		11.1(SEG:82%L:18%) 21.4 19.4(SEG:72% L:5%)	15.2 9.5 9.3
10	92	M	16	Cough Fever	SO2:72% T:39	Dementia	-----	NEG	32.6	9.6 7.8 18.2 17.2	11.5 9 8.7 8.7
11	64	F	26	Cough DP Weak Anorex Dizz VOM Atax	SO2:96% RR:20 PR:98 BP:120/75	-----	-----	NEG	---	5.5(SEG:76.4%L:17%) 21.3 7.3 1.2(SEG:32%L:7%) 5.4(SEG:73%L:5.4%) 18.1	11.4 10.9 10.1 9 14.2 14.1
12	80	M	31	Atax LOC Dp Cough VOM	SO2:.... RR:24 PR:72 T:36.5 BP:93/64	HTN	-----	NEG	---	7.4(SEG:86.3% L:5.4%) 16.6(SEG:86% L:6%) 8.7 25.4(SEG:72% L:8%)	10.5 17.7 13.9 9.9
14	89	F	15	LOC Weak DP P cough LOC DP	SO2:--- RR:14 PR:76 BP:130/80	CKD Dementia	ALLOPURINOL PLAVIX ATOR MEMANTIN	NEG	----	7.2(SEG:75% L:25%) 7.4 13.6(SEG:82% L:7%) 16.3(SEG:85.6 L:6.9)	11.8 12.5 9.1 9.8
15	80	M	2	LOC DP	SO2:76 RR:20 PR:103 BP:80/67	DM HTN BPH	-----	NEG	---	21.7(SEG:85% L:10.5) 21.5(SEG:90% L:10)	10.2 9.5

NU: Number, SYM: Symptom, VS: Vital sign, PMH: Past medical history, DH: Drug history, PCR: Polymerase chain reaction, TROP: Troponin, D cough: Dry cough, P cough: Productive cough, BPH: Benign prostatic hyperplasia, NEG: Negative, L: Lymphocyte, SEG: Segment, N&V: Nausea and Vomiting, WEAK: Weakness, UI: Urinary incontinence, LOC: Loss of consciousness, WEAK +: weakly positive, PTE: Pulmonary thromboembolism, DP: Dyspnea, Dizz: Dizziness, Atax: Ataxia, VOM: Vomiting, A: Age, S: Sex, Anorex: Anorexia.

Table 3. Laboratory data of patients when admitted to hospital

NU	PLT	INR	PTT	BUN	CR	NA	K	BS	AST	ALT	ALP	BIL T	BIL D	ALB	CA	P	MG
1	199	1.1	55	13	0.8	135	4.5	121	53	45	218	1.1	0.4	2.9	9.5	2	2.2
	206			36	1.3	134	4.6		95	73	182			3.1	9.8	3	2.6
	329			42	1.9												
2	187	1	30	16	1.5	136	5.1	---	40	39	61	1.4	0.6	3	7.7	4.1	1.9
	171	1.17	33	20	1.2	134	3.1										2.2
	130			17	0.9		4.7										
3	401	1.3	32	85	2.1	169	4.7	141	44	16	211	0.9	0.3		10.9	1.4	1.9
	249	1.6	45	56	1.5	171	3.6		60	15	185				9.2		2.9
	194			54	1.3	145											
4	211	2	60	43	1.7	151	4	136							10.9		2.9
	240	1.4	43	17	0.8	139	4.3										
	254					132											
5	72	1	34	26	1.8	138	4.5		45	22	22	0.4	0.2	2.5	7.1	2.7	2.8
	283	1.13	35	48	2	140	3.7		32	24	24	1.9	0.6	2.9	6.4	4.9	3
	224			60	2.1	138			62	36							2.3
6	212	1.13	34	55	1.8	145	4.4		29	25	307	0.7	0.2		10.7	5.7	2.4
	187	1.26	31	30	1.4	142	4.5		49	86	330	1	0.4		7.3	2.2	3.5
	140		29	34	1.4				51	33	213						
7	229	1.5	30	52	1.7	138	5.4										
8	97	1.5	58	28	1.4	136	4.2	121	21	12	165	--	---	2.5	8.4	5.1	1.5
	102	2.7	>120						24	19	146			3.1	9.1		3.1
	182	1.7	90														2.7
9	147	1.1	27	18	1.4	145	5.1	266	42	18	103				8.7	2.8	2.9
	170	1.57	33	67	1.9	148	4.7	254	13	10	136				9.7	2.9	2.7
	159	1.62	29	132	4.1	147	5.1		34	16	176				8.2	9.5	2.6
10	39	1	38	19	1.3	137	3.9	109	58	16	186			3.1	9.2	1.9	2.2
	71	1.17	45	39	1.3	133	4.3		54	22	186				9.1	6	2.8
	103	1.2	41	68	1.6												1.7
	79			78	1.7												
11	246	1.3	49	18	1.1	138	4		70	38		2.5	1.1	2.7	9.8	3.2	3
	206	1.12	26	38	0.5	132	3.5		39	41		3.5	0.5	3.1	10	2	1.8
	140	1.52	50	33	0.5				50	94					8.5	4.3	1.5
	73																
12	79	1.15	36	20	1.7	142	5.2	140	62	50	201	1.1	0.4	2.7	9.3	5.4	2.6
	160	1.74	40	26	1.4	148	3.9								8.3	2.2	
	84			40	0.9												
13	285	1.8	>120	68	4	135	2.9	823	152	59	258				9.5	2.8	2.7
	96	1	32	78	6	139	5.5	350	42	55	300				7	3	2.4
	203	1.08	27	53	2.2	142	5.4	255									2.1
14	276	1.2	45	54	2.8	141	3.9		43	42	144	2.3	0.7	3.2	8.7		2.1
	144	1.4	43	48	2.1	140	3.8										
	124			63	2.7	139	4.1										
15	257	1.2	30	84	2.1	148	5.2	117	21	13	194				10.3		2.5
	207			114	2.7	147	6.2								8.2		2.8

NU: Number

INR: international normalized ratio

PTT: Partial thromboplastin time

APT: Activated partial thromboplastin time

BUN: Blood Urea Nitrogen

CR: Creatinine

NA: Sodium

BS: Blood sugar

AST: Aspartate Aminotransferase

ALT: Alanine Aminotransferase

ALP: Alkaline Phosphatase

BIL: Bilirubin

ALB: Albumin

CA: Calcium

P: Phosphorus

MG: Magnesium

Table 4. Laboratory data of patients when admitted to hospital

NU	LDH	CPK	ESR	CRP	IL6	PH	PCO2	HCO3	COVID IGM	COVID IGG	PROCAL	PRO BNP	FERR	B/C
1						7.43	45	22						
						7.32	50	26.4						
2	1282		81	48		7.37	43	25						
	465		74			7.44	40	27.4						
	542					7.45	50	35.2						
3	1448	1005				7.39	51	31						
	914					7.44	38	26						
						7.34	57	31.6						
4	46	38			1.5	7.52	30.3	25						
	509	386				7.49	29	22.4						
	834	67				7.50	32	25						
5	1029	245	11	21	4.8	7.42	44	23	NEG	NEG	0.2			NEG
	1780	314	28			7.38	47	22.2						
	1582	392				7.46	42	24						
6	458				8.7	7.21	76	29.5			0.64			KELEBSIELLA
	494					7.43	55.6	37.5			1.30			
	764					7.49	44	33.9			0.5			
7		112			1.99	7.52	43	21	+	NEG				
						7.43	50	23						
8	675	112			18.7	7.36	45	26	+	NEG				
	630					7.56	21.5	19.6						
	437					7.50	32.9	26.4						
						7.47	30.8	22.5						
9	467		23	48		7.33	59.5	31.7				40.4		
	461					7.5	26.7	21.2						
						7.35	32.5	17.7						
10		754		48	65	7.43	36.5	24.5						
					57	7.42	20.5	23						
					84	7.28	44.3	21.6						
11			77	48	91	7.49	35.6	27.3						ACINTOBACTER
					54	7.45	43.4	30.3						
						7.40	46.5	29.4						
12	590				10	7.45	43.1	30			0.1	20.6		
	706					7.38	49.5	33.8			0.6			
	1136													
13			62			7.42	35.2	24.2			2.56			NEG
						7.38	40.2	22						
14	592		8	48		7.39	51.7	31.2						
	416					7.36	52.8	30.1						
15		57				7.41	38.9	25.1						
						7.26	43	19.4						

NU: Number

FIB: Fibrinogen

Fer: Ferritin

LDH: Lactate Dehydrogenase

CPK: Creatine Phosphokinase (Creatine Kinase)

ESR: Erythrocyte Sedimentation Rate

CPR: C-Reactive Protein

IL6: Interleukin-6 (IL-6)

PCO2: Partial pressure of carbon dioxide

IGM: Immunoglobulin

PROCAL: Procalcitonin

Brain natriuretic peptide (BNP)

Table 5. Para-clinical and laboratory data of patients when admitted to hospital

NU	FIB	FER	FDP	U/A	U/C	ECHO
1						
2				NL	NEG	
3						EF:55% MODRATE MS
4	225			BAC:many BLOOD:4+ WBC:30-35 RBC:20-25	Stenterophomanas malthophilia	
5	631 122			WBC:0-1 RBC:20-25 BOOLD:4+	NEG	
6				WBC:7-9 RBC:6-8 BLOOD:weak+	candida	
7				WBC:1-2 RBC:8-10 BLOOD:1+	NEG	
8	232			WBC:2-3 RBC:2-4 BLOOD:1+		EF:60-65% -MILD PH-PASPP:40 Large hypermobile mass on MV suggestive veg protruding LA&LV Resulting sever MR NO MS.NO PE
9	430	430		RBC:many WBC:2-4 BLOOD:3+		
10						
11				NL		
12						
13			18	WWBC:2-3 RBC:16-18 BLOODp2+	NEG	
14	435			NL	NL	
15				NL		

FIB: Fibrinogen

FDP: Fibrin degradation product

BAC: blood alcohol concentration

VEG: Vegetative

PE: Pleural effusion

MV: Mitral valve

ECHP: Echocardiography

Table 6. Radiographic data of patients when admitted to hospital

	RX	BRAIN CT	CHEST CT
1	KALETRA/ LEVO/ MERO/ LINZ/HQC/IVIG	-----	GGO with bilateral patchy consolidations and thickness of intercellular septal air bronchogram was evident
2	HQC/ KALETRA/ TAMIFLO/ RIBAVIRIN/ MERO/ LINZ/ HY- DROCORTISON	-----	Multiple bilateral GGO
3	HQC/KALETRA/ VANCOMYCIN/LEVO/MERO SPRAY ATROVENT/SEROFLO ATOR/CARVEDILOL	Hypodensity with decreased volume in the left basal ganglia and white matter of the periventricular area frontal horn did not a space-occupying lesion	Disseminated centriacinar emphysema with superiority of upper area. Regular increased thickness of interlobular septa in inferior dependent areas. Mediastinal LAN
4	HQC/OSELTAMIVIR LEVO	Small vessel disease	Bilateral hyperinflation or hyperaeration. Calcified nodules in RLL
5	MERO/ LEVO/ LINZ/HQC/ PLASMA EXCHANGE	-----	Peripheral bilateral GGO
6	KALETRA/ CEFT/ AZIT/ Immediate CPR *	-----	-----
7	LEVO/ CEFEP/ TARGO	-----	-----
8		Small vessel disease	Septal thickening and peribronchial cuffing. Bilateral PE. Collapse consolidation in the bases. Increasing pleural thick- ness.
9	HQC/DEXA AMIKA/CIPRO/KEFLIN	Senile atrophy	Dependent consolidations were evident in both lungs. Image of several bulla scattered in the parenchyma
10	-----	-----	Peripheral dominance of bilateral GGO
11	-----	-----	Peripheral dominance of bilateral GGO
12	-----	Senile atrophy	Peripheral bilateral GGO. Cardiomegaly and 10 ml cyst in the parenchyma
13	MERO/ LEVO/ LINZ/ ACYCLO- VIR	NORMAL	Atelectasis in RLL and LLL. Bilateral pleural effusion
14	CLIN/ CEFT / MERO/ LEVO	Senile atrophy	Bilateral PE. Pericardial effusion. Diffuse peripheral and subpleural GGO. Consolidation was evident in the upper peripheral area. Calcified LAD was evident in the mediasti- num and subsegmental atelectasis in lingula and RML
15	VANCO/ MERO / LEVO	-----	Consolidation in RML and RLL and bilateral patchy GGO with peripheral predominance

In all tables, rows 1 to 15 refer to a specific patient from number 1 to 15

RX : Radiographic examination
 VANCO: Vancomycin
 AZI: Azithromycin
 DEXA: Dexamethasone
 GGO: Ground glass opacity
 ATOR: Atorvastatin
 MERO: Meropenem
 LINZ: Linezolid
 linezolid: Loss of consciousness
 LAN: Lymphadenopathy
 RLL: Right lower lobe
 LLL: Left lower lobe
 RML: Right middle lobe
 PE: Pulmonary embolism
 CIPRO: Ciprofloxacin
 AMIKA: Amikacin
 CLIN: Clindamycin
 CEFT: Ceftriaxone
 HCQ: Hydroxychloroquine
 IVIG :Intravenous immunoglobulin