

Predictive value of epidermal growth factor (EGF) and laminin-5 for clinicopathologic oral squamous cell carcinoma (OSCC) staging and grading in Iranian population

Shima Nafarzadeh¹, Mohammad Moshref², Fatemeh Mashhadi Abbass³,
Zohreh Mohammad Taheri⁴, Arash Poorsattar Bejeh Mir⁵

Department of Maxillofacial Pathology, Dentistry school, Babol University of Medical Sciences, Babol, Iran.

Received: 5 May 2010

Revised: 1 June 2010

Accepted: 24 July 2010

Abstract

Background: Squamous cell carcinoma (SCC) constitutes the main oral malignancy. Parallel to better understanding of molecular and genetic patterns of tumor behavior, more precise correlation of tumor markers such as Epidermal Growth Factor (EGF) and Laminin-5 are sought to estimate macroscopic and microscopic tumor status.

Methods: We conducted a cross-sectional study collecting oral SCC samples during 2006-2007 from Pathology Department of Shahid Beheshti Dental School. Immunohistochemical staining with antibodies against EGFR and laminin-5 along with staining degree were reported by two experienced pathologist including degree of staining (low, medium, high), and pathological grading and clinical staging obtained from medical records.

Results: Forty two patients' paraffin blocks of SCC examined with mean age 58(18.72) yrs ranged between 21-88, female to male ratio of 1.33:1 was observed. The study analyses revealed a significant correlation between the expression of laminin-5 with tumor stage and grade ($P < 0.001$ $r=0.547$ and $r=0.545$ respectively), yet no significant correlation between expression of EGFR and tumor stage or grade ($P=0.894$ $r=-0.018$ and $P=0.543$ $r=0.86$ respectively). Considering high degree of staining and stage IV; sensitivity, specificity, positive predictive value (PPV) and negative predictive value (NPV) of 44%, 54%, 44% and 78% calculated for EGFR and 55%, 78%, 58% and 86% for laminin-5 respectively. Considering high degree of staining and grade 3; sensitivity, specificity, positive predictive value (PPV) and negative predictive value (NPV) of 57%, 57%, 17% and 86% calculated for EGFR and 85%, 82%, 50% and 96% for Laminin-5 respectively.

Conclusion: We concluded that laminin-5 has a better prediction for developing higher tumor stage or grade but further research needed for identifying the precise role of EGFR.

Keywords: Epidermal growth factor, laminin-5, SCC, stage, grade, negative predictive value.

Introduction

The Squamous cell carcinoma (SCC) comprises approximately 94% of all oral malignancies [1]. It is the 8th most common cancer in

male and the 15th most common in female. Overly cancer causes more than 20% of all deaths in the United States annually [2]. It may even reach 50% of all cancers as the overall most frequent cancer in some parts of Asia, es-

1. Assistant Professor, Department of Maxillofacial Pathology, Dentistry school, Babol University of Medical Sciences, Babol, Iran. Email: shima_nafar2004@yahoo.com.

2. Associate Professor, Department of Maxillofacial Pathology, Dentistry school, Shahid Beheshti University of Medical Sciences, Tehran, Iran. Email: moshrefdds@yahoo.com.

3. Assistant Professor, Department of Maxillofacial Pathology, Dental school, Shahid Beheshti University of medical sciences, Tehran, Iran. Email: f_mashhadi_a@yahoo.com.

4. Assistant Professor, Department of Pathology, Masih Daneshvari Hospital, Shahid Beheshti University of Medical Sciences, Tehran, Iran. Email: ddsdr22@yahoo.com.

5. **Corresponding author**, School of Medicine, Iran University of Medical Sciences, Tehran, Iran. Dentistry student, Central student research committee Dentistry school, Babol University of Medical Sciences, Babol, Iran, Tele/fax: +0981112294718, a.poorsattar@mubabol.ac.ir

pecially in India. The Oral cancer incidence reported as 1.13-1.75/100000 in Iran which encompasses most commonly for oral SCC with male preponderance [3, 4].

Genetic and molecular changes are important factors in the outcome of disease and may help in target therapy [5]. Epidermal Growth Factor Receptor (EGFR) is a transmembrane protein which binds to Epidermal Growth Factor (EGF) and TGF α thus regulates cellular growth [6]. The relation between expression of EGFR and clinicopathological parameters in oral squamous cell carcinoma have been evaluated in several researches; and over expression of EGFR was correlated with poor prognosis in head and neck malignancies [7-9]. Previously shown that Laminin-5 is a main molecule of basement membrane which helps the arrangement of normal cells but in tumors it helps the attachment of cells to their surrounding stroma and accelerates their migration [10]. Many studies suggested that laminin-5 γ^2 is relevant in tumor invasion in oral cavity [11, 12]. It has been shown that laminin-5 increases the risk of transforming premalignant lesions to in situ or invasive malignancies [6.] We aimed to investigate the correlation between expression of EGFR and laminin-5 with clinical staging and microscopic grading in Iranian patients suffering from oral SCC (OSCC).

Methods

This cross-sectional study conducted during 2006-2007 was based on patients with OSCC referred to Oral and Maxillofacial Pathology Department of Shahid Beheshti Dental School, Tehran, Iran. Tumor samples were formalin - fixed, embedded in paraffin wax and stored for varying periods of time. Hematoxylin and Eosin stains were prepared for each sample. The tumor grade and clinical stage were assessed by two expert pathologists in a blinded manner using standard pathologic criteria. Other demographic and clinical data were obtained from medical records.

Immunohistochemistry: The expression of EGFR (clone: M 7262) and laminin-5 (clone: M 7232) were assessed by immunohistochemistry using murine monoclonal antibody (Dako cytometry, Denmark). For each, a 5 μ m section was cut from paraffin blocks and mounted on salinized slides. Deparaffination and rehydration performed and Methanol instilled to block endogenous peroxidase. Diaminobenzidine solution was also used as a chromogen. Positive and negative controls were included in each run [13].

Evaluation of slides: To quantify EGFR expression a total score calculated using the product of a proportion score and intensity score. The proportion score showed the fraction of positive stained tumor cells. (0 = none 1= < 10% 2= 10-50% 3=50-80% 4=>80%). The intensity score represented the estimated staining intensity (0= no staining 1 = weak 2 = moderate 3 = strong), the total score ranged from 0 to 12. Tumors were classified to high, moderate, low and no EGFR expression using a cut- off value: 0=0, 1-3=low, 4-8=moderate, 8-12=high [13].

For counting γ^2 -positive cells, 4 optical fields of 200X observed. The γ^2 -positive cells were divided into the three groups: first group included counts up to 20-positive cells within all the 4 fields, second 21-50 cells and the third included the number of positive cells over than 50 [14].

For the statistical analysis, categorical variables demonstrated with frequencies and numeric data displayed as mean (\pm standard deviation). The correlation between ordinal variables was also tested by Kendall's tau rank correlation. Positive predictive values (PPV) and negative predictive values (NPV) were adjusted with previously reported annual incidence of Oral SCC from Iran. The two-tailed χ^2 and P value <0.05 were considered statistically significant.

Results

This study performed on 42 patients' paraffin blocks. The mean age of the patients was 58 (18.72) yrs ranged 21-88. Twenty four (57.1%) patients were female and 18 (42.9%) male. The OSCC was seen most frequently in specimens from tongue (%47.6) followed by buccal mucosa (%16.7, gingiva (%16.6),), palate (7.1%), retro molar mucosa (4.8%), mouth floor (4.8%) and alveolar mucosa (2.4%). Eleven patients (26.19%) fall into each stage I-III and 9 (21.42%) patients were diagnosed as stage IV. Pathologic study clarified 18(42.85%), 17 (40.47%) and 7 (16.66%) patients had microscopic grading I, II and III respectively (Table 1, 2). Significant correlation was found between laminin-5 expression and clinical stage and tumor grade ($P < 0.001$ $r = 0.547$ and $r = 0.545$ respectively). No significant correlation was found between EGFR expression and clinical stage and tumor grade ($P = 0.894$ $r = -0.018$ and $P = 0.543$ $r = 0.86$ respectively). Degree of EGFR and Laminin-5 expression is shown in Table 1 and 2. Considering high degree of staining and stage IV; sensitivity, specificity, positive predictive value (PPV) and negative predictive value (NPV) of 44%, 54%, 44% and 78% calculated for EGFR and 55%, 78%, 58% and 86% for Laminin-5 respectively. Considering high degree of staining and grade 3; sensitivity, specificity, positive predictive value (PPV) and negative predictive value (NPV) of 57%, 57%, 17% and 86% calculated for EGFR and 85%, 82%, 50% and 96% for Laminin-5 respectively. Moreover there was a significant correlation between Degree of laminin-5 expression regarding degree of Epidermal Growth Factor Receptor (EGFR) expression ($P = 0.047$, $r = 0.27$) (Table 3).

Discussion

We analyzed the expression of EGFR and laminin-5 in oral squamous cell carcinoma. Relative even distribution into different clinical stage clarified with the evidence of benign

Table1. Epidermal growth factor receptor (EGFR) expression in relation to clinical stage and microscopic grade

Clinical stage	EGFR expression			Total
	Low	Moderate	High	
I(n=)	2	4	5	11
II(n=)	4	3	4	11
III(n=)	1	4	6	11
IV(n=)	4	1	4	9
Total	11	12	19	42
Microscopic grade				
I(n=)	5	6	7	18
II(n=)	4	5	8	17
III(n=)	2	1	4	7
Total	11	12	19	42

Table2. Laminin-5 expression in relation to clinical stage and microscopic grade

Clinical stage	Laminin -5 expression			Total
	Low	Moderate	High	
I(n=)	8	2	1	11
II(n=)	2	8	1	11
III(n=)	1	5	5	11
IV(n=)	1	3	5	9
Total	12	18	12	42
Microscopic grade				
I(n=)	11	4	3	18
II(n=)	0	14	3	17
III(n=)	1	0	6	7
Total	12	18	12	42

Table 3. Degree of laminin-5 expression in comparison with the degree of Epidermal Growth Factor Receptor (EGFR) expression.

Expression of EGFR	Laminin-5 expression			Total
	Low	Moderate	High	
Low	8	2	1	11
Moderate	4	6	2	12
High	5	11	3	19
Total	6	19	17	42

trend in microscopic examinations. Mean age of patients was similar to previous studies, though older lower range obtained (21 vs. 4) [3, 15]. A somewhat female predominance (female/male ratio 1.33:1) signified changing epidemiologic patterns of the disease probably due to higher tendency of smoking in women. The most commonly affected site was tongue, although a recent study from Iran illustrated the lip as the most frequent site besides male preponderance. We did not calculate annual inci-

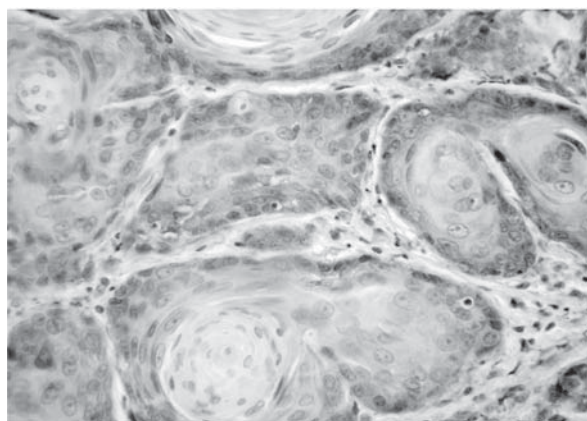

Fig. 1. EGFR expression in a tumor with grade I and stage I.

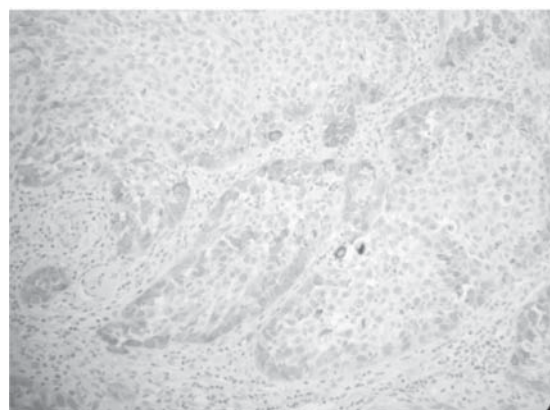

Fig. 2. Laminin-5 expression in a tumor with grade II and stage II.

dence of oral SCC, yet based on previously reported incidence of less than 2% in comparison to other reports from the western countries, it seems that the notable lower incidence caused by lower alcohol consumption, a well known risk factor, presumably due to Islamic religious customs [4]. Nonetheless since we received patients from the all over country as a referral, female predominance should be negotiated better and socially searched and scheduled by the assumption of plausible increased tendency to smoking. Our study displayed significant correlation between laminin-5 expression and clinical stage or grade but no significant correlation was seen between EGFR expression and clinical stage or grading. Although EGFR found to be a non-sensitive non-specific biomarker, it had a considerable NPV for high clinical staging and microscopic grading. Besides, it was revealed that laminin-5 may be specific with strong NPV to predict high OSCC clinical stage (versus stage I-III) and being specific and sensitive enough with significant NPV for grade 3 microscopic with a given degree of staining, hence the proper evaluation of the immunohistochemical EGFR expression is still a matter of debate. Pertaining to Laminin-5, our findings in this study were in commitment with results of Nordemar et al and Kawano et al studies [11,12]. Lomuzio et al speculated that there was no relation between degree of staining and tumor stage

[13]. This incontinency may be due to uneven distribution of samples into various tumor stages. Considering EGFR expression and tumor stage and grade, we found similar results with Klaus et al, Ekberg et al and Shiratsuchi et al studies[12,16,17], even though, Yamada et al, found a significant correlation between EGFR and tumor grade which could be resulted from higher proportion of samples from oral floor and different antigen retrieval heating system[9]. More In-Vivo and in-Vitro experiments are yet to be accomplished to demonstrate conclusive evidence-based facts.

Conclusion

Our study confirmed laminin-5 to be a valuable prognostic biomarker in patients with oral squamous cell carcinoma and further researches is required to clarify the role of EGFR more precisely.

Acknowledgment

The authors would like to thank the Deputy of research, Dental school, Shahid Beheshti University of Medical Sciences for supporting this study.

References

1. Neville S, Damm D. Allen M and Bougot J. Oral and Maxillofacial Pathology. 2nd ed. Philadelphia: WB Saunders Co; 2009; p.356.
2. Regezi JA, Sciubba JJ, Jordan R. Clinical pathologic correlation. 4th ed. Missouri AM: WB Saunders Co; 2008; pp. 52-6.
3. Fahmy MS, Sadeghi A, Behmard S. Epidemiologic study of oral cancer in Fars Province, Iran. Community Dentistry and Oral Epidemiology 2006; 11(1):50-58.
4. Ghamani G, Zarei MR, Rad M, Hashemipoor M, Haghdooost AA. Epidemiologic aspects of oral and pharyngeal cancer in kerman province, south eastern Iran. Iranian J publ Health 2009;38(2):90-7
5. Ernest J, Stoter R, Bloemena E. The importance of EGFR in squamous cell carcinoma of the oral cavity treated with surgery and postoperative radiotherapy. Int J Radiat Oncol Biol Phys 2006; 65(5): 1323-29.
6. Yukiko O, Nakanishi Y, Gotoh M. Epidermal growth factor receptor gene amplification is correlated with laminin-5 expression in oral squamous cell carcinoma cell lines. Cancer Lett 2002; 175:197-204.
6. Hirsch FR, Varella-Garcia M, Bunn PA. Epidermal growth factor receptor in non-small-cell lung carcinomas: Correlation between gene copy number and protein expression and impact on prognosis. J Clin Oncol 2003; 21(3): 3798-807.
7. Dassonville O, Formento JL, Francoual M. Expression of epidermal growth factor receptor and survival in upper aerodigestive tract cancer. J Clin Oncol 1993;11(2): 1873-8.
8. Yamada T, Takagi M. Evaluation of EGFR in squamous cell carcinoma of the oral cavity. Oral surg Oral Med Oral Pthol 1992; 73: 67-70.
9. Ryan M.C, Tizard R, Van Devanter D.R. Cloning of the Lam A3 gene encoding the alpha 3 chain of the adhesive ligand epiligrin. J Biol Chem 1994; 269(36): 22779-22787.
10. Nordermar S, Hogmo A, Lindholm J. Laminin-5 gamma 2 : a marker to identifying mucosal lesions at risk for tumor development. Anticancer Res 2003; 23(6): 4985-9.
11. Kawano K, Yanagisawa S. Predictive value of Laminin-5 and membrane type 1-matrix metalloproteinase expression for cervical lymph node metastasis in T1 and T2 squamous cell carcinoma of the tongue and floor of the mouth. Head Neck 2006; 28(6): 525-33.
12. Klous L, Gilgert S, Guenther G. High EGFR expression predicts poor prognosis in patients with squamous cell carcinoma of the oral cavity and oropharynx. Oral Oncol 2007; 43(2): 193-8.
13. Lomuzio L, Della M, Milillo L. Prognostic value of differential expression of Laminin-5 gamma 2 in oral squamous cell carcinoma: correlation with survival. Oncol Rep 2007; 18(4): 793-800.
14. Andisheh Tadbir A, Mehrabani D, Heydari ST. Primary malignant tumors of orofacial origin in Iran. J Craniofac Surg. 2008; 19(6):1538-41.
15. Ekberg T, Nestor M, Engstrom M. Expression of EGFR, HER2, HER3, HER4 in metastatic squamous cell carcinoma of the oral cavity and base of tongue. Int J Oncol 2005; 26(5): 1177-85.
16. Shiratsuchi T, Ishibashi H. Inhibition of epidermal growth factor induced invasion by dexametasone and AP-1 in human squamous cell carcinoma cell lines. J cell physiol 2002; 193: 340-8.